



Pierre FAJADET

F, 58 ans

Cl: douleurs base droite et hypochondre droit
fièvre, frissons

Bio: HL PNN

VS augmentée



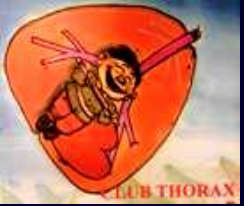

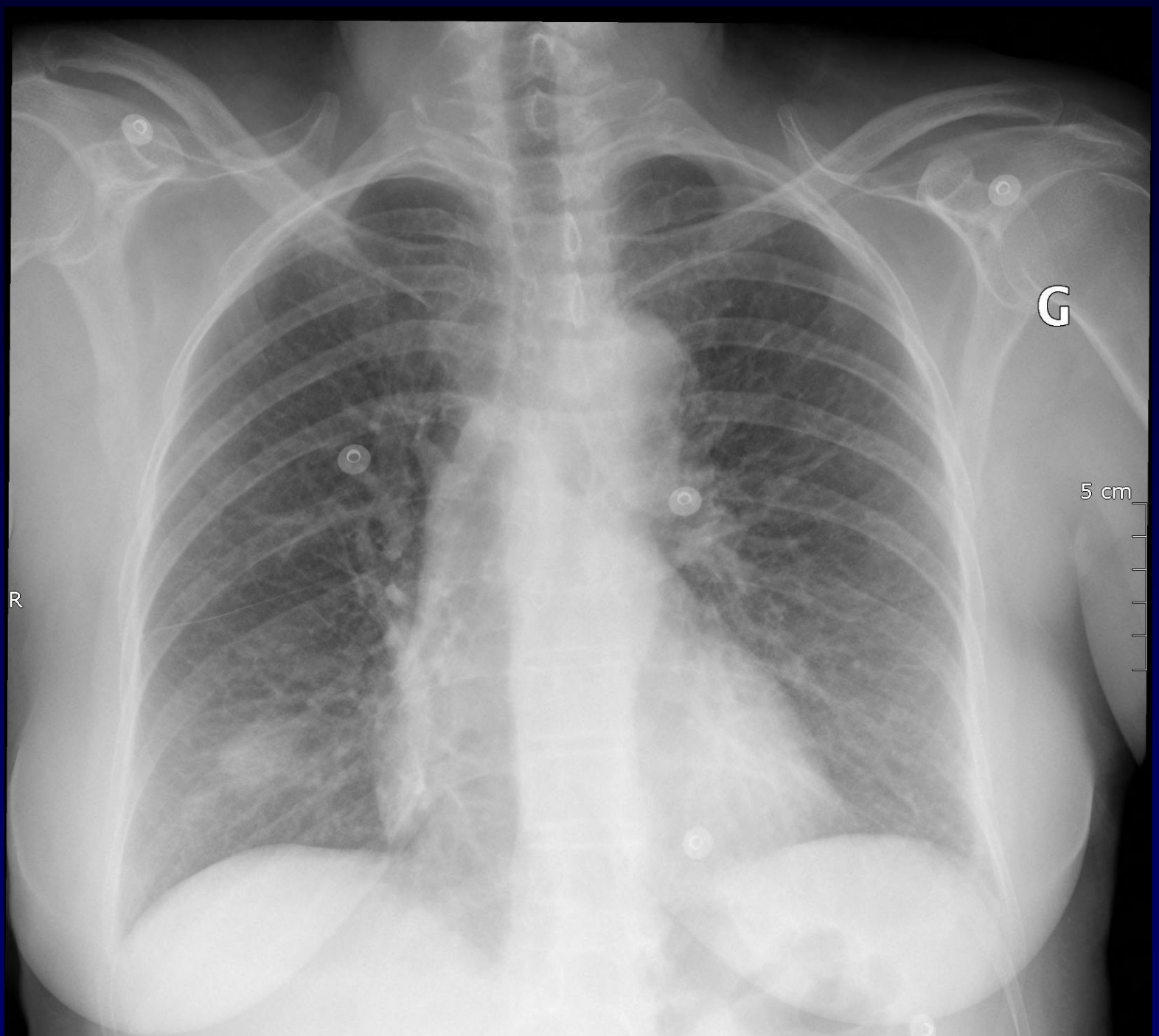

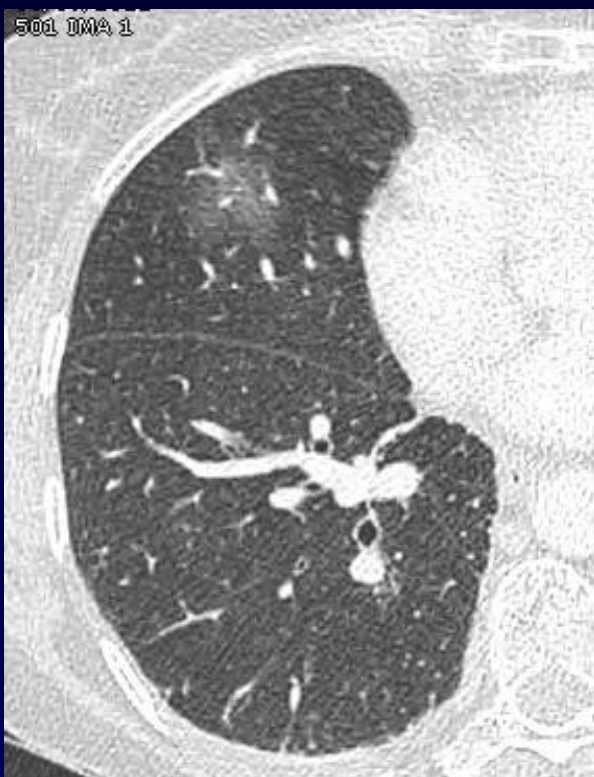

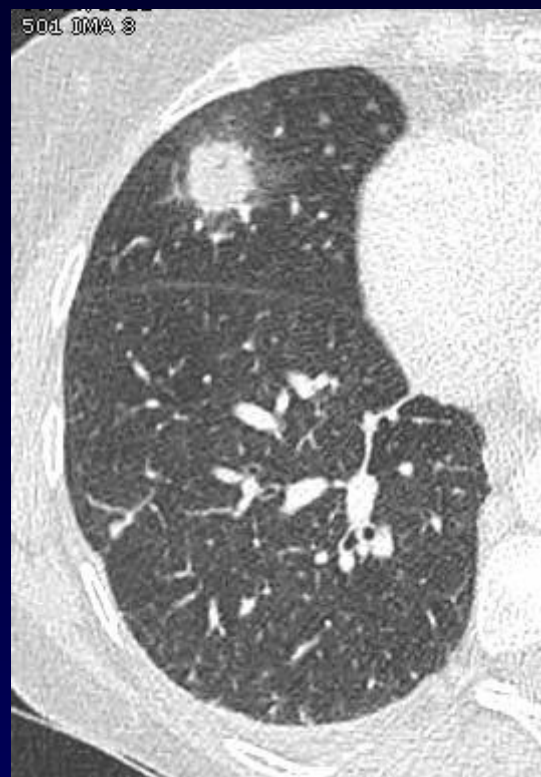

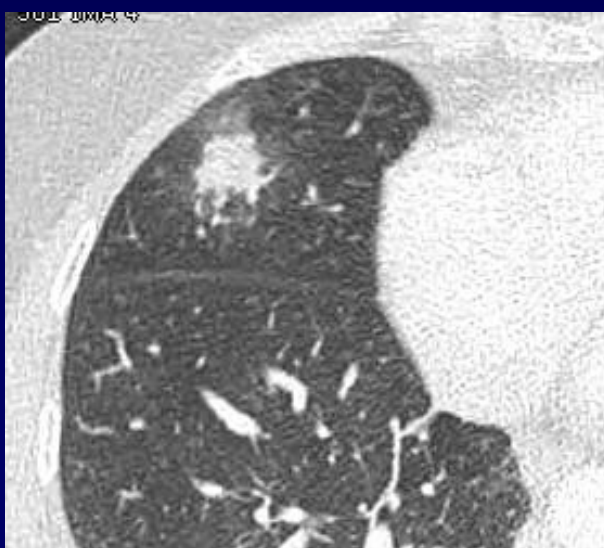

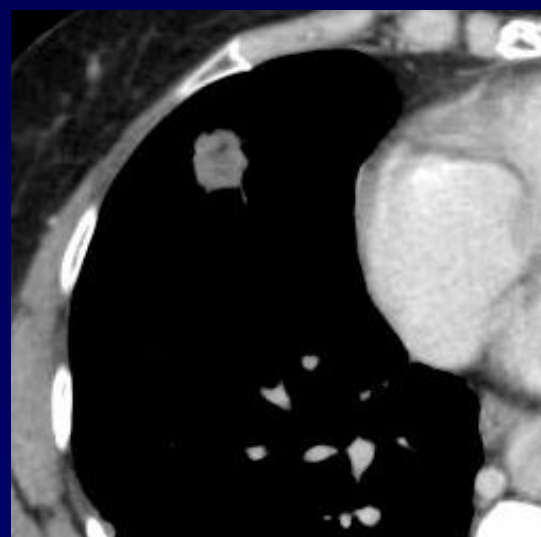

IMA 11



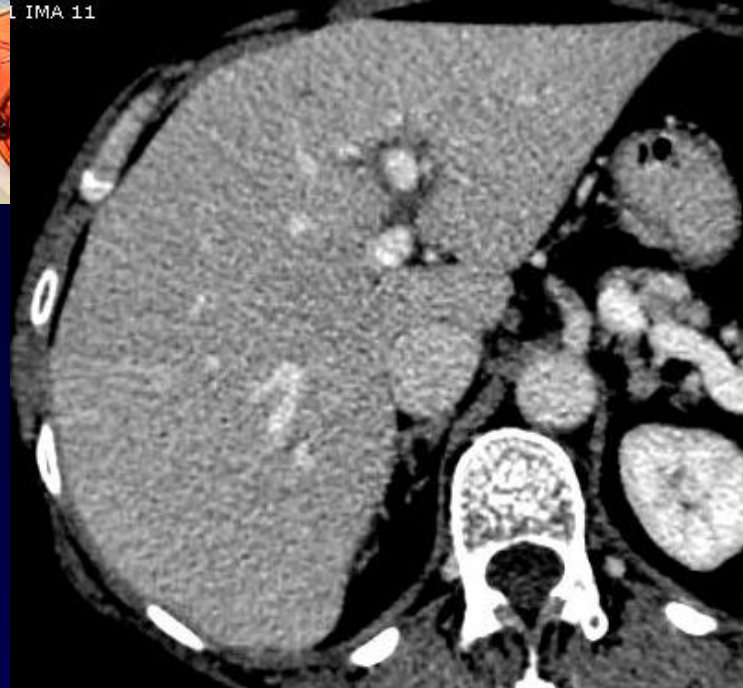

7/2012
MA 16

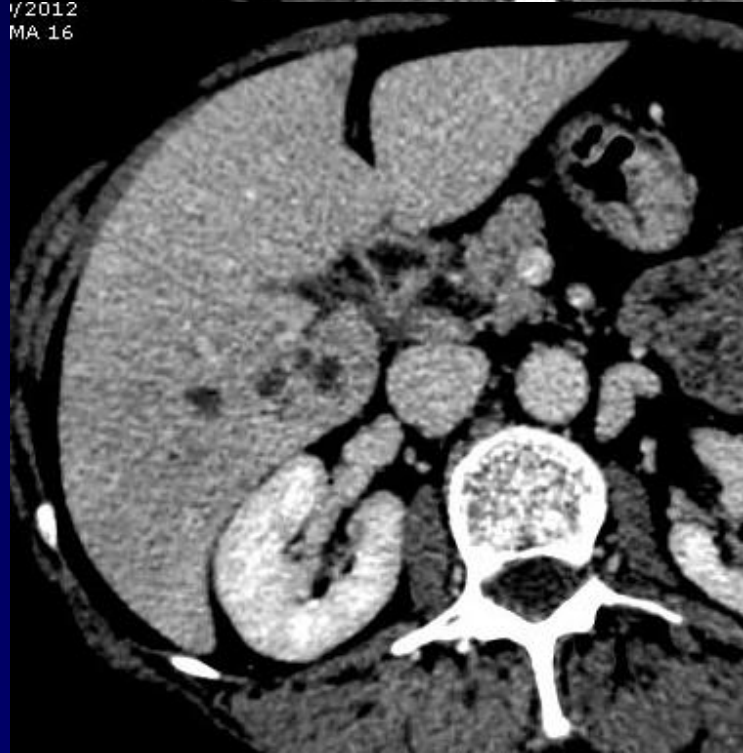

7/09/2012
01 IMA 12



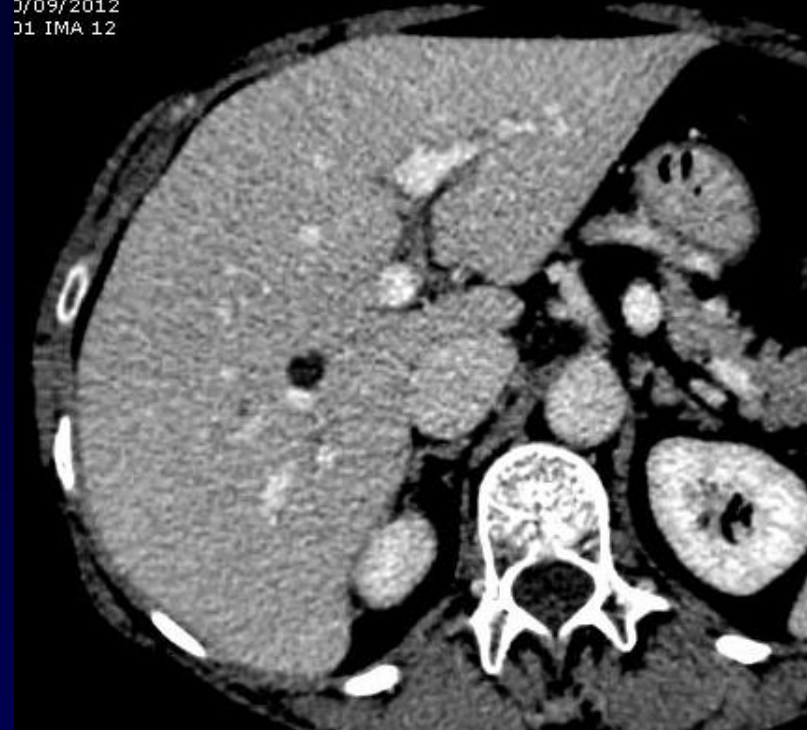

IMA 12





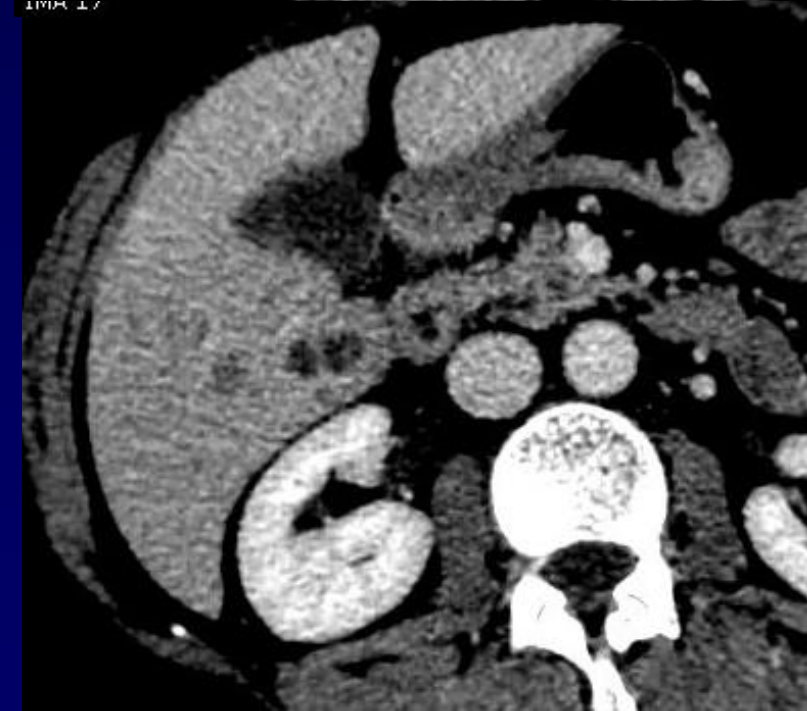

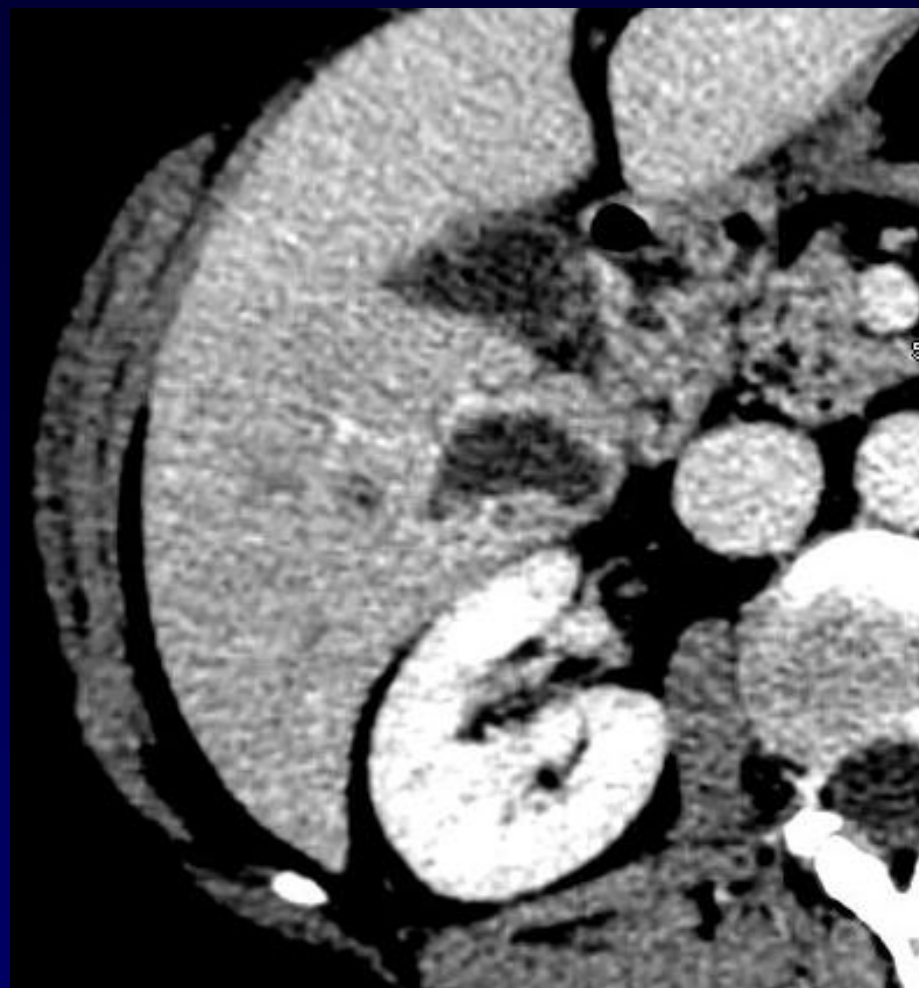

1954
2012
A 20

AST





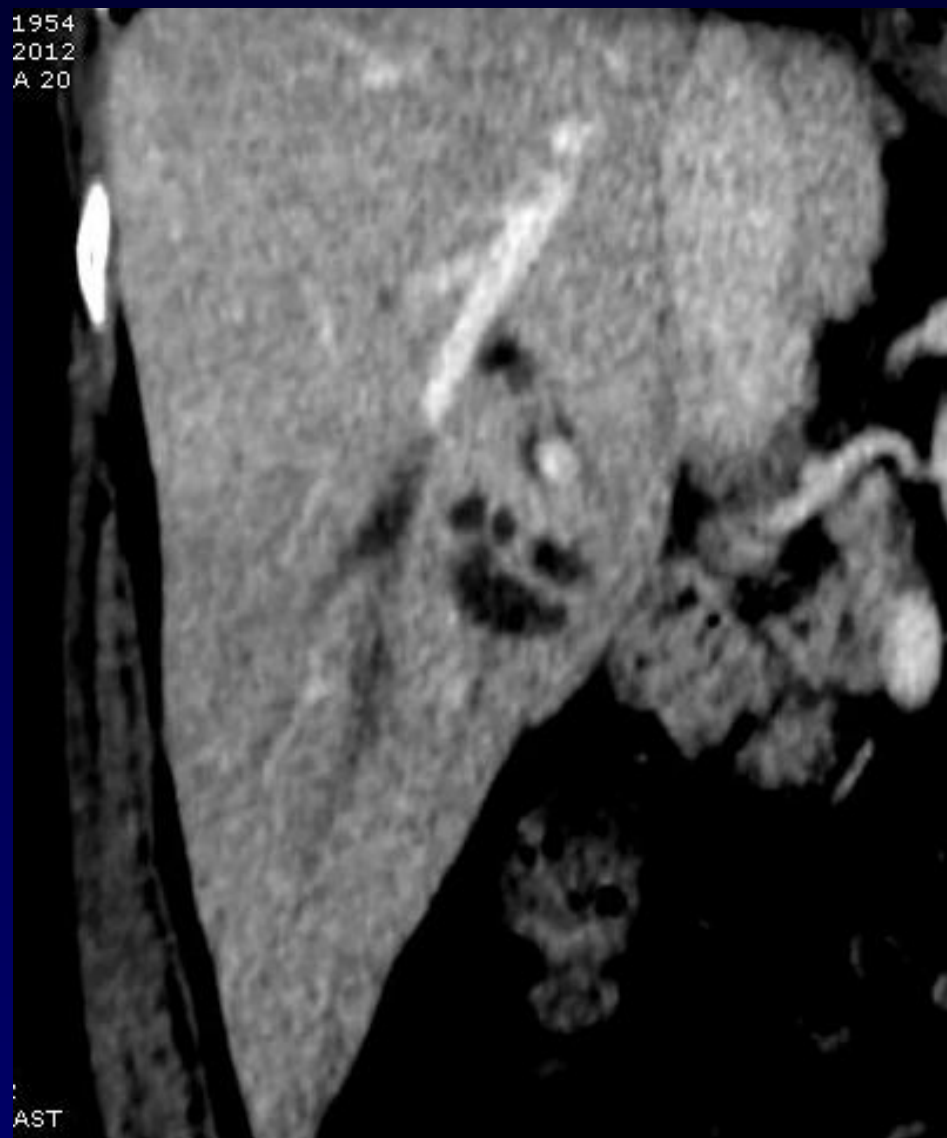

Diagnostic ?



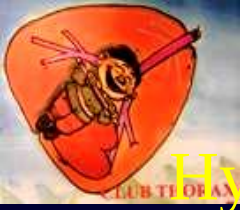

Hypothèse la plus probable: Abscès du S V avec pyléphlébite
hépatique droite et infarctus septique lobaire moyen

Mais Ponction de l'abcès hépatique et hémocultures:
Klebsiella Pneumoniae: Sens inverse?

Effectuer des hémocultures répétées après ponction +++

Evolution favorable sous Ciflox- Rocéphine

Lederman ER, Crum NF. Pyogenic liver abscess with a focus on Klebsiella pneumoniae as a primary pathogen: an emerging disease with unique clinical characteristics. Am J Gastroenterol. 2005 Feb;100(2):322-31.